





# OVERVIEW

Ataxia is a medical ailment instigated by loss of function in the cerebellum and and/or dysfunction of its pathways (brain stem, spinal cord).

Ataxia may be caused by damage to — or degeneration of — the nerve cells in or near the cerebellum. Ataxia can also be caused by genes inherited by the ancestors.





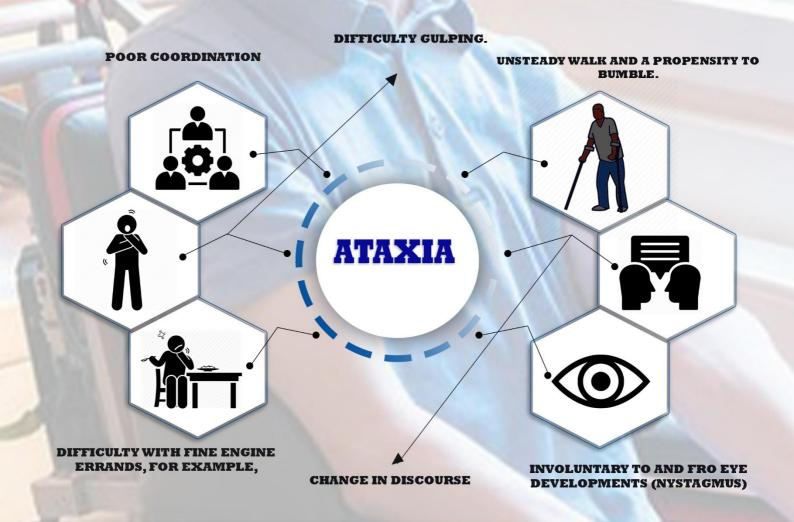

### **PATIENT VIDEO**



Patient shares his experience after stem cell therapy for Spinocerebellar Ataxia treatment

https://www.youtube.com/watch?v=xV3lycMXkVE



Patient with Spinocerebellar Ataxia 1 with Diabetes
Mellitus shares her experience after stem cells

https://www.youtube.com/watch?v=45gMVrg7sdA



The Patient from Uttarakhand, Physiotherapy Session for Spinocerebellar Ataxia | Stem Cell Therapy |

https://www.youtube.com/watch?v=YihTcTYAlEg



Patient shares his experience after stem cell therapy for Spinocerebellar Ataxia treatment SCCI

https://www.youtube.com/watch?v=ExDpUPny0xQ&t=2
3s



Physiotherapy session for Motor Neuron Disease patient during stem cell Therapy at SCCI Stem Cells

https://www.youtube.com/watch?v=NPEa3c4\_-5E



Best Treatment For Ataxia | Stem Cell therapy For Ataxia | Safe And Effective Treatment |

https://www.youtube.com/watch?v=AopEOGJyJc4





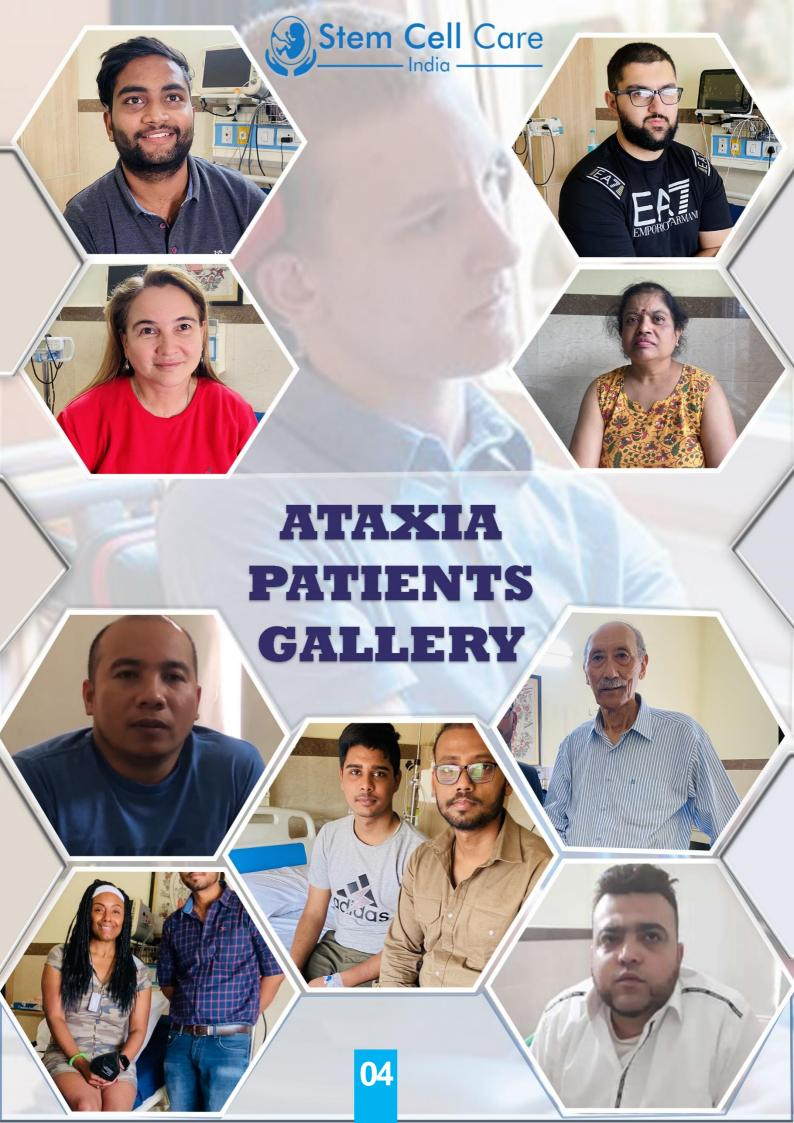

### HADDY DATIENTS





### MR ARYAN GUPTA

Came from Meerut for Spinocerebella Ataxia Type 1 treatment

### PATIENT STORY

My name is Aryan, I was diagnosed with Ataxia Type-1 and started to take treatment in AIIMS. But after some time, I didn't get improvement in my condition. Then, I searched about stem cell treatment and came to cross SCCI. Their staff is very friendly and professional. I am very glad that I come across them.

www.stemcellcareindia.com info@stemcellcareindia.com +91 8743024344





#### Rash Yaday

1 review



Thanks to the stem cell Care India, Julie is now able to stand without any difficulty, swallow better and her hands have amended too, as equated to before getting the treatment. She was enthralled by the care she had gotten during her treatment here in India. She also claimed that the facilities were extremely hygienic and the food was great too.



Response from the owner a year ago

Thank you so much for your feedback - Stem Cell Care India

#### Zaman Londonium

1 review

#### ★★★★★ 5 months ago

I am very pleased to receive stem cell treatment for my mother from Stem cell care India as well they are very friendly and co-operative in all aspects. Finally i am very greatful to Mr Adil who helps me lot after arrival into India AKM Quamruzzaman

Barrister & Solicitors for England & Wales.



Response from the owner 5 months ago

Thank you for your feedback

Stem Cell Care India



# OUTCOME ATAXIA PATIENTS





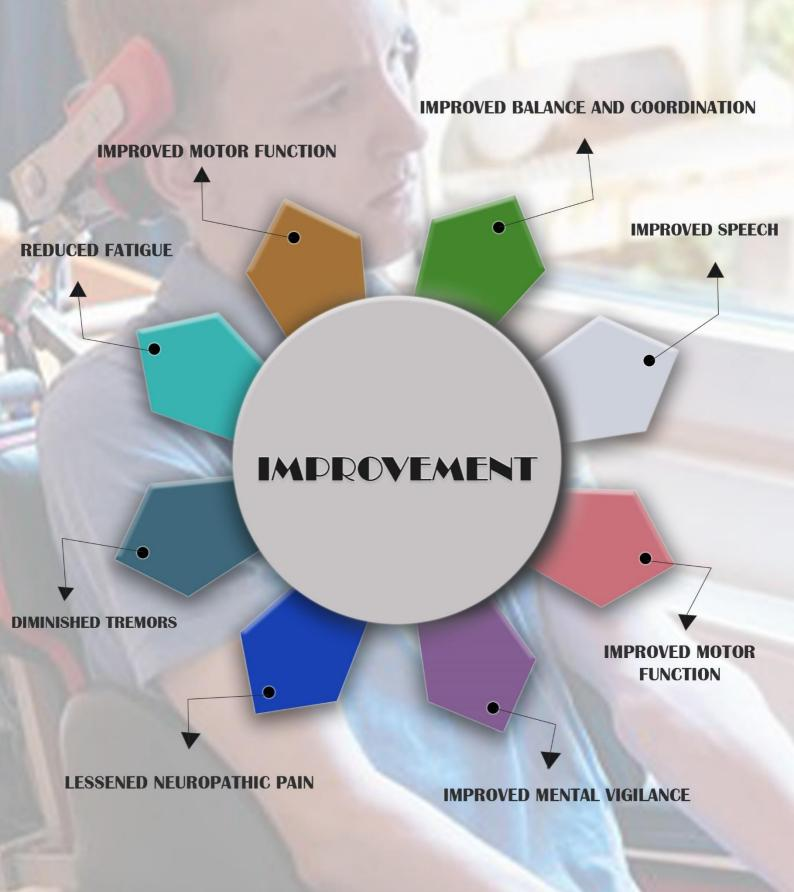

#### Naina

29 years, Sikkim, 2016

Naina undergoes stem cell treatment for Ataxia and would like to recommend it to everyone with similar conditions. She underwent stem cell therapy with Stem Cell Care India and is very happy and contended with the results she got.



### **Triana**

47 year old, Canada, 2017

Triana underwent stem cell treatment and has experienced improvements ever since. She was diagnosed with ataxia at the age of 42. She decided to contact the doctors in SCCI in India. Ł e y guided me well once I visited India for the treatment. I am free of this disease now.

#### Juana

35 years, Belgium, 2018

Following this comprehensive treatment package with Stem Cell Care India, Juana saw quite a lot of substantial improvements in her condition as she suRered from Ataxia from 2016. She had more controlled balance, less exhaustion and was able to walk quicker than before she began the stem cell treatment for ataxia with SCCI.

#### Andrew 64 years, US, 2020

In January 2020, Andrew was diagnosed with Ataxia. He came to India in March 2020 for his stem cell treatment with Stem Cell Care India. After the treatment, now, he is able to walk around self-reliantly without the need of assistance.

#### Rosemary 44 years, UK, 2019

Rosemary has been suRering from Ataxia for a lengthy time; her daughter and husband were keenly eyeing for a health centre to help improve her condition which was deteriorating. Ley finally found a solution when they discovered Stem Cell Care India. Ley are glad to receive the treatment from here.



#### Naomi 18 years, UK, 2022

Hello, I am Naomi, and my sister Zoey-18, has been suffering from Ataxia, and even after years of physiotherapy, her muscle control has showcased minimal improvement. We were upset with the developments and wanted to seek medical treatments to help her feel better and gain control of her muscles in Torso and limbs. So I started seeking medical therapies and treatments to help my sister. It was then I learned about stem cell therapy and what it could do for people suffering from Ataxia, After this, I found stem cell care in India and their plans to be the most economical for my sister's treatment. So we booked our appointments then and there and traveled to India for the therapy. We were taken care of in the most profound way possible. My sister recovered quickly after the treatment and felt better after a few days of rehab.



#### Mary 29 years, Australia, 2020

Hello, I am Mary Wilheim from Australia. Due to my brother's progressing degeneration in muscle control, I started seeking another way out of his predicament. We were already giving him physiotherapy and other occupational therapies to help his situation. After seeking a load of other therapies over the internet, I learned about Stem Cell treatment for my brother's condition. After pursuing a lot of medical practitioners who could help, we learned about Stem Cell Care in India. Stem Cell Care India helped us in gaining an understanding of how Stem Cell treatment would help my brother and also helped in booking our appointments as soon as possible. After our appointments were booked, we came to India for the treatment and were cared for in the most brilliant way possible. As a result, my brother shows signs of recovery and betterment now.



#### Marley 26 years, Canada, 2022

Marley was analyzed with Ataxia in 2012 and he has been undergoing physiotherapy on a regular basis since then. Discontented with the outcomes. he investigated for a better treatment alternate for his case and found stem. cell therapies in India quite effective. He decided to get the treatment via SCCI. Before treatment, his symptoms were poor balance, trouble in walking, an incapability to articulate her words and raise her voice and also decreasing muscle strength and energy. After a short stay in the hospital and a specialized all-inclusive treatment protocol, Marley was feeling back to his old self in such a small time span.



#### Loren 15 years, UK, 2021

Just six months ago before undergoing adult stem cell therapy for ataxia via Stem Cell Care India. Loren was inept to stand or move around without restrictions and without any support. Moreover, she experienced loss of trunk control, speech impairments, double vision and eye control damage or nystagmus. Now, she is able to walk around self-reliantly without the need of assistance. Besides the progresses in walking and motor function. Loren has said that she has seen other advances in communication; swallowing, trunk control and her dual vision just 3 months post treatment.



PATIENT NAME	AGE	DISORDER	COUNTRY	YEAR OF TREATMENT	FOLLOW-UP FEEDBACK
Ejaz Khan	45	Sports Injury	Afghanistan	2017	Shakes in the hands gone. Able to get out of the wheelchair.
Berley	6	Autism	Canada	2018	Speech and cognitive abilities improved. Balance amended while sitting.
Justin	32	Muscular dystrophy	Brazil	2017	Balance and feet strength improved. Was able to get out of wheelchair unaided.
Mohd. Kasim	72	Type 2 Diabetes	Kuwait	2019	100 % bladder control was there and patient's sugar levels were under control.
Wasim Jafar	39	Motor Neuron Disease	Ghana	2020	Muscle strength improved. Able to live a better and healthier life than before.
Kevin	12	Ataxia	USA	2020	Walking was improved to a great extent. Patient was able to balance himself better.
Jim Mark	29	Liver Cirrhosis	Lebanon	2019	The patient's liver function improved and is able to eat food in a better way.
Rajesh Batra	41	Optic nerve atrophy	India	2018	Was able to see and detect light better and the eyesight improved a lot.
Kelly	33	Retinitis Pigmentosa	Australia	2020	After the treatment, visual field test results were better. Field of view and night vision also improved.
Kristeen	37	Macular Degeneration	Taiwan	2019	Day & night vision became better with improved vision for objects & light.
Marie Bella	45	ILD	USA	2017	Patient recovered from the disease in a short span of time and is now living a better life.
Tony Joseph	54	Muscular Dystrophy	USA	2017	The patient's condition improved with regenerative medicine and physiotherapy both combined.
Ram Manohar	62	Optic neuritis	India	2017	Improved bilaterally in vision sharpness, visual field and is able to see far off things better now.
Mohd. Kadar	41	Muscular Atrophy	Qatar	2018	Enhancements in awareness, responsiveness and Better sensory stimulation.
Fendi Morrson	78	Anti-ageing	UK	2019	The patient was able to get rid of wrinkles and the skin became supple and younger than before.
Valson	67	Osteoarthritis	Indonesia	2020	Is now able to use the staircase without the need for handrail. Walking and gait has become much better.
Zachary	17	Friedrich's Ataxia	Canada	2015	Able to stand up, bend over and touch the floor for the first time in 3 years.



PATIENT NAME	AGE	DISORDER	COUNTRY	YEAR OF TREATMENT	FOLLOW-UP FEEDBACK
Mark Morrison	58	Type 1 Diabetes	Canada	2017	Blood glucose levels were brought under control and foot ulcer also got cured.
Jordan	72	Heart disease	Germany	2018	Heart's ejection reaction improved a lot. Was able to live a healthier life after the treatment.
Pranjal Saxena	6	Cerebral palsy	India	2018	General muscle strength improved and considerable betterment in mobility and coordination.
Jospeh	46	Brain injury	Germany	2017	Much better results of improvement in awareness, responsiveness and sensations.
Ahmed Aksar	38	Multiple Sclerosis	Pakistan	2019	After treatment, the patient was able to walk at normal pace up to few kms.
Ashley	34	Ataxia	UK	2018	Able to stand up, bend down and touch the floor with ease and smoothness.
Oscar	42	ALS	USA	2020	Breathing and swallowing function improved greatly.
Zubina	51	CKD	Afghanistan	2017	Was able to survive without kidney transplant successfully.
Carl Smith	61	Rheumatoid arthritis	Germany	2018	Was able to use the staircase after a long time of 4 years. Pain in the knees also subsided.
David Paul	44	Spinal cord injury	Scotland	2019	Balance improved a lot while sitting. The patient is able to walk and stand in a much stable way.
She <mark>hz</mark> ad Ali	4	Autism	India	2017	Speech became clear and socially more affable. Balance and mobility also improved.
Sri Rangnath	45	Multiple sclerosis	Hungary	2018	Increased muscle strength was seen. The patient was able to sit and stand for long after the treatment.
Natalie	32	Glaucoma	Australia	2020	Was able to see objects at a distance in a better way after the treatment.  Eyesight also improved.
Kathrine	16	Ataxia	England	2019	Balance of the body improved and is now able to walk properly without any support.
Thomas Clark	44	Retinopathy	South Africa	2017	Vision was improved significantly and the patient was able to see things in a better way.
Preetpal Singh	58	Osteoarthritis	USA	2018	Balance improved significantly and there was increased sensation in legs was seen.



PATIENT NAME	AGE	DISORDER	COUNTRY	YEAR OF TREATMENT	FOLLOW-UP FEEDBACK
Jessica Kukreja	42	Traumatic brain injury	USA	2017	Tremors in the legs decreased with time and there was better stability in the legs.
Amy Jackson	3	Cerebral Palsy	Argentina	2020	Vivid increase in appetite and motor abilities also improved to a great extent.
Smith Bross	24	Spinal Cord Injury	Australia	2019	There were some amazing improvements observed after the treatment and the patient was able to walk better.
Rakesh Kumar	32	Duchenne Muscular Dystrophy	India	2015	Able to extend his limbs fully.
Jim Vishoot	35	Traumatic Brain Injury	USA	2015	Tension reduced in facial muscles. Strength in his legs increased.
Katharina Adler	35	Ataxia	Canada	2015	Walking improved considerably.
Andrew Ricci Wallace	3	Cerebral Palsy	Australia	2016	Stopped choking while drinking and the gastric emptying problem had improved and could eat food more than just mushy consistency.
Mr. Yusuf	32	Multiple Sclerosis	Nig <mark>eria</mark>	2015	Better balance, no double vision and improved sensation on her right side of the face.
Parul Dev	8	Cerebral Palsy	USA	2015	Gained partial independence in her daily activities.
Akiki Juliet	6	Batten Disease	Lebanon	2015	Spasticity disappeared and his grip returned.
Ross Taylor	32	SCA 2	Zimbawe	2016	Spasticity disappeared and his grip returned.
Milan Ayan	8	Autism	Afghanistan	2016	Episodes of stumbling after waking disappeared.
Carl Stevens	57	Ischemic Optic Neuropathy	USA	2015	Able to speak in complete sentences more than ten words.
Mr. Brandon	19	Multiple Sclerosis	Australia	2015	Able to perceive light sources.
Mr. Osama	26	Amyotrophic Lateral Sclerosis	Ghana	2016	Able to walk at normal pace for a few km.
Md Rasheed	53	Traumatic Brain Injury	Pakistan	2015	Breathing improved; swallowing improved with less hiccup episodes.
David Robert Blair	33	SCA 1	Scotland	2015	Regained consciousness.

PATIENT NAME	AGE	DISORDER	COUNTRY	YEAR OF TREATMENT	FOLLOW-UP FEEDBACK
Imran Khan	26	Traumatic Brain Injury	Bangladesh	2015	Increased balance and trunk strength.
Sana Naaz	2	Cerebral Palsy	Pakistan	2015	Dramatic increase in appetite.
Gabor Bocskai	19	Cerebral Palsy	Hungary	2015	Balance improved while sitting. Improvements in reading.
Ahmed	33	SCA 3	Afghanistan	2016	Choking during meals reduced.
Jessica	22	Traumatic Brain Injury	USA	2015	Tremors in the hands disappeared. Able to get out of the wheelchair unaided.
Jordan	13	Glucose Transporter Deficiency Syndrome	USA	2015	Speech and cognitive skills improved.
Sachin	43	ALS	India	2016	Balance improved while sitting.
Smith	59	Bulbar ALS	Australia	2016	Able to get out of the wheelchair unaided.
Kevin	37	Heart Disease	Australia	2015	Heart's ejection fraction improved from 20% to 50%.
Josephine Stramiello	3	Cerebral Palsy	Zimbawe	2015	Overall muscle strength improved.
Shazad Ali	7	Cerebral Palsy	Iraq	2016	Balance and trunk strength improved.
Kymberly Graf	19	SCA 2	Canada	2016	Mobility and coordination improved considerably.
Michael	12	Autism	Australia	2016	Sensation improved.
Amy Lewis	2	Brain Injury	USA	2016	Improvements in awareness, responsiveness and sensory stimuli.
Sumaiya	9	Epilepsy	Pakistan	2016	Balance improved and climbed stairs unaided.
Gurmeet Singh	26	Friedrich's Ataxia	Australia	2016	Balance improved and increased sensation in the legs.
Lukas Nguyen	3	Traumatic Brain Injury	USA	2016	Muscle strength improved.
Maria	5	Autism	Romania	2016	Temper tantrums significantly reduced.
Mark Godzilla Yu	6	Autism	USA	2014-2016	Behavioural, language and social skills improved. Speech became clear and socially more amiable.
Raghav Sharma	12	Autism	India	2015	Able to dress himself and comb his hair.
Swati Verma	23	Ataxia	India	2016	Balance improved and climbed stairs without assistance.



Mitchell Pacis 6 Autism Australia 2015 Speech improved and started to usingle words.  Undisclosed 39 Glaucoma South Africa 2016 Improvements bilaterally in visual acuity, visual field and VEP in post treatment eye exam.  Nate Redman 17 SCA 7 USA 2016 Improvements in speech and bala Revin 58 Huntington's Disease USA 2016 Balance and mobility improved. Grup cane for walking.  Paul Thomas 13 Hereditary USA 2014-2016 Improvements in balance and speech you cane for walking.  Paul Thomas 143 Hereditary USA 2014-2015 Convulsive tremors ceased. Gaine some bladder control.  Undisclosed 12 Muscular USA 2015 Increase in muscle strength.  Paghav 21 Spinal Cord India 2014 First treatment—vision improved considerably and could raise right completely. Scond treatment—nisignificant changes were seen.  Rajiv Saluja 52 Multiple Sclerosis India 2016 First time—1100 % bladder control was achieved. Second treatment—120 % bladder control was achieved. Second treatment—120 first plate to was achieved. Se	PATIENT NAME	AGE	DISORDER	COUNTRY	YEAR OF TREATMENT	FOLLOW-UP FEEDBACK
Undisclosed 39 Glaucoma South Africa 2016 Improvements bilaterally in visual field and VEP in positreatment eye exam.  Nate Redman 17 SCA 7 USA 2016 Improvements in speech and bala Kevin 58 Huntington's Disease Disease  Paul Thomas 43 Hereditary Ataxia  Rashid Ali 50 Multiple Sclerosis  Undisclosed 12 Muscular Dystrophy  Raghav 21 Spinal Cord India 2014 First treatment—vision improved considerably and could raise right completely. Second treatment—misginificant changes were seen.  Rajiv Saluja 52 Multiple Sclerosis  Robert Frank 49 Hereditary USA 2015-2016 First time—100 % bladder controws a chieved. Second time in 201 BP became normal and stopped taking his BP medication that he v taking since 1998.  Robert Frank 49 Hereditary Ataxia  Russ Kleve 58 FSHD Muscular Dystrophy  Sachin Goel 28 Limb Girdle Muscular Dystrophy  Susan Monica 41 Multiple Sclerosis  Single words.  Improvements bilaterally in visual field and VEP in positreatment—in Singlificant changes were seen.  Valking and gait has improved. Falling has reduced.  Sachin Goel 28 Limb Girdle Muscular Dystrophy  Susan Monica 41 Multiple Sclerosis England 2014-2016 Balance improved and the convulsions reduced.  Undisclosed 30 SMA3 Indonesia 2014-2016 Does not get asthmatic bronchitts during seasonal change.	Maya Madura	7	Epilepsy	Hungary	2015-2016	Seizures had stopped and speech became better.
Nate Redman 17 SCA 7 USA 2016 Improvements in speech and bala Kevin 58 Huntington's Disease USA 2016 Balance and mobility improved. Grup cane for walking.  Paul Thomas 143 Hereditary Ataxia Plant Sclerosis	Mitchell Pacis	6	Autism	Australia	2015	Speech improved and started to utter single words.
Kevin       58       Huntington's Disease       USA       2016       Balance and mobility improved. Grup cane for walking.         Paul Thomas Flynn       43       Hereditary Ataxia       2014-2016       Improvements in balance and specific provents in balance and specific provents.         Rashid Ali       50       Multiple Sclerosis       Bangladesh Sclerosis       2014-2015       Convulsive tremors ceased. Gaine some bladder control.         Undisclosed       12       Muscular Dystrophy       USA       2015       Increase in muscle strength.         Raghav Lakhotia       21       Spinal Cord India       2014       First treatment—vision improved considerably and could raise right completely. Second treatment—on significant changes were seen.         Rajiv Saluja       52       Multiple Sclerosis       First time—100 % bladder control.         Rajiv Saluja       52       Multiple Sclerosis       First time—100 % bladder control.         Robert Frank Sclerosis       49       Hereditary Ataxia       USA       2016       First time—100 % bladder control.         Robert Frank Flynn       49       Hereditary Ataxia       USA       2015-2016       Able to stand in the shower without support for an extended time.         Russ Kleve       58       FSHD Muscular Dystrophy       USA       2016       Walking and gait has improved. Falling has reduced.      <	Undisclosed	39	Glaucoma	South Africa	2016	acuity, visual field and VEP in post-
Paul Thomas Flynn	Nate Redman	17	SCA 7	USA	201 <mark>6</mark>	Improvements in speech and balance.
Rashid Ali	Kevin	58		USA	2016	Balance and mobility improved. Gave up cane for walking.
Sclerosis Undisclosed 12 Muscular Dystrophy Raghav Lakhotia 21 Spinal Cord India Lakhotia 2014 First treatment—vision improved considerably and could raise right completely. Second treatment—n significant changes were seen.  Rajiv Saluja 52 Multiple Sclerosis India 2016 First time—*100 % bladder control was achieved. Second time in 201 BP became normal and stopped taking his BP medication that he vitaking since 1998.  Robert Frank Flynn 49 Hereditary Ataxia USA 2015-2016 Able to stand in the shower without support for an extended time.  Russ Kleve 58 FSHD Muscular Dystrophy USA 2016 Walking and gait has improved. Falling has reduced.  Sachin Goel 28 Limb Girdle Muscular Dystrophy Susan Monica Glenn 41 Multiple Sclerosis Fingland 2014-2016 Balance improved and the convulsions reduced.  Timothy Graf 45 SCA2 USA 2015 Able to use the stairs without the hof the handrail.  Undisclosed 30 SMA3 Indonesia 2014-2016 Does not get asthmatic bronchitis during seasonal change.		43		USA	2014-2016	Improvements in balance and speech.
Raghav Lakhotia  21 Spinal Cord Injury  Raghav Lakhotia  21 Spinal Cord Injury  Rajiv Saluja  52 Multiple Sclerosis  Rajiv Saluja  52 Multiple Sclerosis  Robert Frank 49 Hereditary Ataxia  Russ Kleve  58 FSHD Muscular Dystrophy  Sachin Goel  Sachin Goel  28 Limb Girdle Muscular Dystrophy  Susan Monica Glenn  41 Multiple Sclerosis  Dystrophy  Susan Monica Glenn  45 SCA2  USA  2015 Able to use the stairs without the Information and the convulsions reduced.  India  2014 First trreatment—vision improved considerably and could raise right completely. Second treatment—nisignificant changes were seen.  First time—•100 % bladder control was achieved. Second time in 201 BP became normal and stopped taking his BP medication that he vaking since 1998.  USA  2015-2016 Able to stand in the shower without support for an extended time.  Walking and gait has improved. Falling has reduced.  Improvements in shoulder muscle improvement in stamina.  Susan Monica 41 Multiple Sclerosis  Timothy Graf  45 SCA2  USA  2016 Balance improved and the convulsions reduced.  Timothy Graf  45 SCA2  USA  2015 Able to use the stairs without the Info the handrail.  Undisclosed  30 SMA3 Indonesia  2014-2016 Does not get asthmatic bronchitis during seasonal change.	Rashid Ali	50	·	Bangladesh	2014-2015	Convulsive tremors ceased. Gained some bladder control.
Lakhotia Injury considerably and could raise right completely. Second treatment—en significant changes were seen.  Rajiv Saluja 52 Multiple Sclerosis India 2016 First time—•100 % bladder control Was achieved. Second time in 201 BP became normal and stopped taking his BP medication that he viaking since 1998.  Robert Frank Flynn 49 Hereditary Ataxia USA 2015-2016 Able to stand in the shower without support for an extended time.  Russ Kleve 58 FSHD Muscular Dystrophy USA 2016 Walking and gait has improved. Falling has reduced.  Sachin Goel 28 Limb Girdle Muscular Dystrophy India 2015 Improvements in shoulder muscle improvement in stamina.  Susan Monica 41 Multiple England 2014-2016 Balance improved and the convulsions reduced.  Timothy Graf 45 SCA2 USA 2015 Able to use the stairs without the for the handrail.  Undisclosed 30 SMA3 Indonesia 2014-2016 Does not get asthmatic bronchitis during seasonal change.	Undisclosed	12		USA	2015	Increase in muscle strength.
Sclerosis  Was achieved. Second time in 201 BP became normal and stopped taking his BP medication that he vaking since 1998.  Robert Frank Flynn  Russ Kleve  S8 FSHD Muscular Dystrophy  Sachin Goel  Limb Girdle Muscular Dystrophy  Susan Monica Glenn  41 Multiple Sclerosis  Find SCA2  USA  2015-2016  Able to stand in the shower without support for an extended time.  Walking and gait has improved. Falling has reduced.  Improvements in shoulder muscle improvement in stamina.  Susan Monica 41 Multiple England Sclerosis  Find SCA2  USA  2015  Able to use the stairs without the hof the handrail.  Undisclosed  30 SMA3  Indonesia  2014-2016  Does not get asthmatic bronchitis during seasonal change.		21		India	2014	considerably and could raise right arm completely. Second treatment—•no
Flynn Ataxia support for an extended time.  Russ Kleve 58 FSHD Muscular Dystrophy USA 2016 Walking and gait has improved. Falling has reduced.  Sachin Goel 28 Limb Girdle Muscular Dystrophy India 2015 Improvements in shoulder muscle improvement in stamina.  Susan Monica Glenn 41 Multiple Sclerosis England 2014-2016 Balance improved and the convulsions reduced.  Timothy Graf 45 SCA2 USA 2015 Able to use the stairs without the hof the handrail.  Undisclosed 30 SMA3 Indonesia 2014-2016 Does not get asthmatic bronchitis during seasonal change.	Rajiv Saluja	52		India	2016	taking his BP medication that he was
Dystrophy  Sachin Goel  28 Limb Girdle Muscular Dystrophy  Susan Monica Glenn  41 Multiple Sclerosis  Timothy Graf  45 SCA2  USA  USA  2015 Improvements in shoulder muscle improvement in stamina.  Balance improved and the convulsions reduced.  Timothy Graf  45 SCA2  USA  2015 Able to use the stairs without the hof the handrail.  Undisclosed  30 SMA3  Indonesia  2014-2016 Does not get asthmatic bronchitis during seasonal change.		49		USA	2015-2016	Able to stand in the shower without a support for an extended time.
Muscular Dystrophy  Susan Monica Glenn  41 Multiple Sclerosis  England  2014-2016  Balance improved and the convulsions reduced.  Timothy Graf  45 SCA2  USA  2015  Able to use the stairs without the hof the handrail.  Undisclosed  30 SMA3  Indonesia  2014-2016  Does not get asthmatic bronchitis during seasonal change.	Russ Kleve	58		USA	2016	
Glenn Sclerosis convulsions reduced.  Timothy Graf 45 SCA2 USA 2015 Able to use the stairs without the hof the handrail.  Undisclosed 30 SMA3 Indonesia 2014-2016 Does not get asthmatic bronchitis during seasonal change.	Sachin Goel	28	Muscular	India	2015	Improvements in shoulder muscle & improvement in stamina.
Undisclosed 30 SMA3 Indonesia 2014-2016 Does not get asthmatic bronchitis during seasonal change.		41		England	2014-2016	
during seasonal change.	Timothy Graf	45	SCA2	USA	2015	Able to use the stairs without the help of the handrail.
	Undisclosed	30	SMA3	Indonesia	2014-2016	
Travis Ashton  18 Traumatic Brain  USA  2015-2016  The major change was seen in the control of his mouth and drooling improved significantly.	Travis Ashton	18	Traumatic Brain Injury	USA	2015-2016	
Valerie Crowter 51 Hereditary Canada 2014-2016 A huge reduction in the frequency severity of cramps in her legs.	Valerie Crowter	51	-	Canada	2014-2016	A huge reduction in the frequency and severity of cramps in her legs.











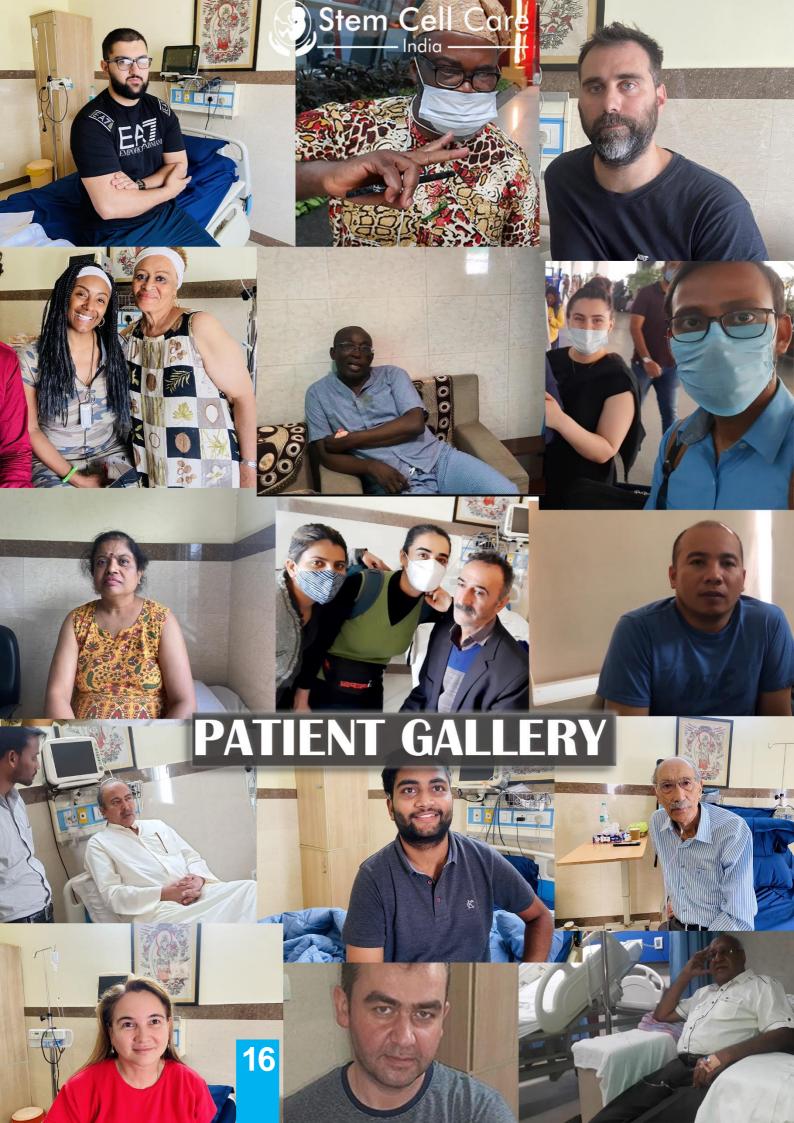

- info@stemcellcareindia.com
- International Patients: +91 8743024344, Indian Patients: +91 7838223336





+91 8743024344, +91 7838223336







